

Obstet Gynecol Sci 2019;62(6):469-473 https://doi.org/10.5468/ogs.2019.62.6.469 pISSN 2287-8572 · eISSN 2287-8580

Fetal autonomic malfunction as a marker of fetal distress in growth-restricted fetuses: three case reports

Igor Victorovich Lakhno¹, Schmidt Alexander²

¹Kharkiv Medical Academy of Postgraduate Education, Kharkiv, Ukraine; ²Biomagnetic Center, Hans Berger Department of Neurology, Jena University Hospital, Friedrich Schiller University, Jena, Germany

Fetal growth restriction (FGR) is characterized by fetal compromise and delayed neurological maturation. We report 3 cases of early FGR in the 26th week of gestation, based on hemodynamic Doppler monitoring, conventional cardiotocography, and non-invasive fetal electrocardiography (NI-FECG). Fetal heart rate variability (HRV), beat-to-beat variations, and fetal autonomic brain age scores (fABASs) were normal despite the absence of umbilical diastolic flow in the first case and the pregnancy continued to 30 weeks. NI-FECG helped achieve better fetal maturity. Fetal HRV and fABASs were low in the second and third cases. Fetal demise occurred soon in both cases. We conclude that NI-FECG could be a prospective method for the detection of fetal distress in early FGR.

Keywords: Fetal distress; Fetal growth restriction; Embryonic and fetal development

Introduction

Fetal growth restriction (FGR) is known as an intrauterine pathological condition that is associated with diseases later in life [1]. Chronic placental insufficiency is an underlying cause of fetal malnutrition and deterioration. Early-onset FGR is a severe condition characterized by disturbed uteroplacental and/or umbilical hemodynamics [2]. Fetal distress could be a satellite of FGR and is an indication for cesarean delivery [3,4].

Fetal heart rate variability (HRV) is a prospective approach to monitoring fetal well-being and neurological maturation [5,6]. Cardiotocography (CTG) is based on the investigation of the mechanical events of ventricular blood ejection [7]. Non-invasive fetal electrocardiography (NI-FECG) is feasible to detect true cardiocycles in the initial bioelectrical processes. Therefore, NI-FECG is more applicable for the evaluation of fetal autonomic function than CTG [2,8]. The validity of the amplitude of mode (AMo), stress index (SI), short-term variations (STV), and long-term variations (LTV) in fetal distress detection was demonstrated in a previous study [9]. The AMo is the number of intervals corresponding to the mode value in a percentage of the sample size. The AMo and SI reflect the activity of sympathetic regulation [5]. The fetal autonomic brain age score (fABAS) is a descriptor of fetal neurodevelopment [1,10,11]. It is based on a systems biology

approach that applies universal principles of evolution and self-organization to describe the functional development of the fetus. The fABAS estimates the gestational age by means of a multivariate linear model based on fetal HRV indices. The coefficients of fABAS are the result of a learning set of around 500 magnetocardiography recordings of normally developing fetuses between 19 and 40 weeks of gestation from the Jena Study Centre [11]. In this paper, we focus on NI-FECG as a supplementary method to be used in combination with ultrasound Doppler technologies to diagnose fetal distress in early-onset FGR. For this purpose, we present 3 cases wherein NI-FECG provided more precise information about autonomic control for the detection of fetal distress.

Received: 2018.11.27. Revised: 2019.05.10. Accepted: 2019.06.30. Corresponding author: Igor Victorovich Lakhno Kharkiv Medical Academy of Postgraduate Education, 58 Amosova str., Kharkiv 61176, Ukraine E-mail: igorlakhno71@gmail.com

https://orcid.org/0000-0002-7914-7296

Copyright © 2019 Korean Society of Obstetrics and Gynecology

Articles published in Obstet Gynecol Sci are open-access, distributed under the terms of the Creative Commons Attribution Non-Commercial License (http://creativecommons. org/licenses/by-nc/3.0/) which permits unrestricted non-commercial use, distribution, and reproduction in any medium, provided the original work is properly cited.

Obstetrics & Gynecology Science

Vol. 62, No. 6, 2019

Case report

Case 1. A primigravida woman aged 26 years at 26 weeks of gestation was admitted to the division of maternal-fetal medicine. FGR with disturbed uteroplacental and umbilical hemodynamics was diagnosed via ultrasound. No maternal comorbidities were noted. Diastolic flow in the umbilical artery (UA) was absent. A pulsatile index >95th percentile and an absent a-wave in the ductus venosus (DV) were noted. Pulsations of the umbilical vein (UV) were detected. The conventional CTG pattern was non-reactive. A course of betamethasone was initiated. NI-FECG tracing was obtained from the maternal abdominal wall using Cardiolab Babycard equipment (the KhAI Medica Scientific Research Centre, Kharkiv, Ukraine) [1,8]. The sampling rate was 500 Hz. The study protocol was approved by the Bioethics Committee of the Kharkiv Medical Academy of Postgraduate Education (registration No. 0105U002865). The NI-FECG data was rather surprising. The tracing of beat-to-beat variations (an analog of the ultrasound CTG curve) demonstrated a reactive pattern in the nonstress test and normal LTV (=34.4 ms) and STV (=6.0 ms) variables (Fig. 1). The levels of HRV markers of fetal distress were 943 (SI) and 66% (AMo). These descriptors were normal. The calculation of the fABAS gave a value of 0.03 standard deviations (SDs) of weeks of gestation below the mean of the normal population from the Jena Study Centre. This value indicated that the autonomic maturation was within the normal range. Observation and fetal monitoring were prolonged to 30 weeks of gestation. A male baby weighing 820 g, 35 cm in length, with a 26-cm head circumference and Apgar score of 5 \rightarrow 6 was delivered via cesarean section. The newborn was passed to the neonatal resuscitation unit and was discharged from the hospital 36 days later.

Case 2. A pregnant woman aged 30 years was admitted to the division of maternal–fetal medicine at 26 weeks of gestation. She had attended irregular antenatal visits, which revealed no abnormalities. She had a blood pressure of 140/90, a pulse of 82 per minute, and unremarkable labora-

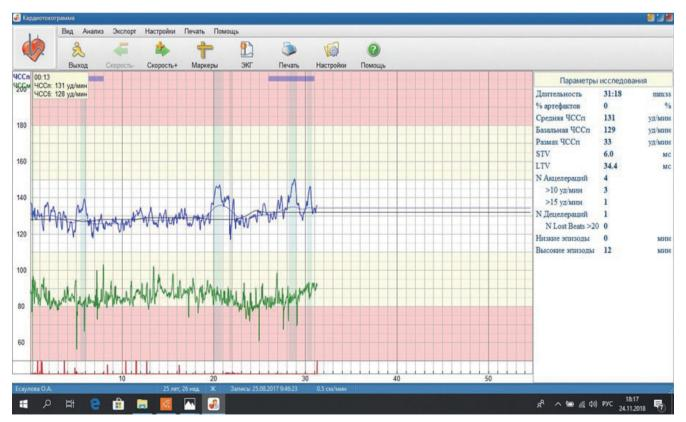

Fig. 1. The tracing of beat-to-beat variations (an analog of the ultrasound cardiotocography curve) in case 1. Blue line is fetal beat-to-beat variatiations curve and green one is maternal. The blue line crossing the fetal heart rate pattern shows the estimated basal heart rate (baseline). The gray shaded areas show the detected accelerations and decelerations.

tory findings with a trace of proteinuria in urinalysis. She had no prodromes suggestive of arterial hypertension. She had mild pre-eclampsia and early-onset FGR. No maternal medical diseases were known. The reversed diastolic component in the UA, absent a-wave in the DV, and UV pulsations were found. Non-reactivity was detected on the CTG record, but the fetal heart rate was normal. An investigation of beatto-beat variations using NI-FECG demonstrated fetal nonreactivity with a decreased value of STV (=1.2 ms) and a lack of accelerations. Two decelerations were found on this tracing. The HRV variables were also pathological: SI, 3102; AMo, 85%. The fABAS value of 3.89 SD of weeks of gestation below the mean of the normal population indicated a clear reduction in autonomic maturation/activity outside the normal range. Fetal antenatal death occurred the next day. Labor was induced. She delivered a stillborn male baby weighing 410 g, 27 cm in body length, and with a 19-cm head circumference.

Case 3. A 26-year-old pregnant woman was admitted to the department of maternal–fetal medicine at 26 weeks of gestation. Early FGR, reversed diastolic umbilical blood UA flow, reversed DV a-wave, and UV pulsations were found. Conventional CTG tracing was non-reactive. No further clinical or instrumental pathological findings were detected in this case. An assessment of fetal HRV by NI-FECG revealed non-reactivity with low STV (=1.8 ms) and lack of accelerations. The HRV descriptors were pathological: SI, 2104; AMo, 81%. The estimated value of the fABAS was 3.85 SD of weeks of gestation below the mean of the normal population, which indicated fetal autonomic malfunction. Furthermore, antenatal fetal death occurred in several days. She delivered a stillborn male baby weighing 440 g, 29 cm in body length, and with a 19-cm head circumference.

Discussion

Timely and precise diagnosing of fetal distress is an issue in perinatology. FGR is a condition detected and monitored using ultrasound techniques. Thus, the estimated fetal weight and amniotic fluid index are markers of FGR [2,3]. Hemodynamic Doppler waveform analysis is very popular nowadays, but the specificity and sensitivity of absent or reversed blood flow in the UA, DV, or UV pulsations are not maximal [2]. For this reason, it remains unclear whether it is preferable to prolong observation (especially before 30 weeks of gestation) to achieve better fetal maturity or to perform urgent cesarean section and continue treatment in the neonatal resuscitation unit. Based on this, cesarean section is indicated in cases of FGR, according to a protocol adopted in Ukraine. Some variables of CTG are used for the detection of fetal distress in growth-restricted fetuses [1,6].

The results of these cases support the possible prospect of NI-FECG clinical implementation. NI-FECG could provide higher temporal resolution and could be used for the investigation of PQRST morphology [3,8,9,12,13]. The data of the

Study author	Study title	Conclusion
Fuchs et al. [14]	Fetal heart rate monitoring using maternal abdominal surface electrodes in third trimester: can we obtain additional information other than CTG trace?	Higher values of T/QRS ratio in FGR pregnancies with normal and reduced cerebro-placental ratio than in control group regardless of the result of CTG examination may indicate minimal worsening of intrauterine fetal well-being in growth retarded fetuses.
Fuchs [3]	Values of T/QRS ratio in pregnancies complicated by intrauterine growth restriction.	T/QRS ratio may be useful in assessing fetal well-being in FGR pregnancies; however, future studies are needed to determine typical ranges of T/QRS ratio in pregnancies complicated by IUGR.
Lakhno [8]	Fetal non-invasive electrocardiography contributes to better diagnostics of fetal distress: a cross- sectional study among patients with preeclampsia.	The results suggest that fetal NI-FECG monitoring is more objective than conventional CTG.
Reinhard et al. [13]	Comparison of non-invasive fetal electrocardiogram to Doppler cardiotocogram during the 1st stage of labor.	This non-invasive NI-FECG presents an alternative, reliable and accurate assessment for fetal well-being during the 1 (st) stage of labor.

Table 1. Recent studies of the non-invasive fetal electrocardiography (NI-FECG) clinical feasibility

CTG, cardiotocography; FGR, fetal growth restriction; IUGR, intrauterine growth restriction.

Obstetrics & Gynecology Science

Vol. 62, No. 6, 2019

studies that have been reported and are available on PubMed from the last decade are promising (Table 1) [3,12-15]. The quality of fetal heart rate patterns registered by NI-FECG from 24 to 28 weeks of gestation was found to be very good [1]. These terms were described as a period of neurological maturation. Therefore, NI-FECG variables could be sensitive markers of fetal well-being. Previous findings reflected the considerable false-positive fetal distress diagnoses based on hemodynamic Doppler monitoring and conventional CTG [4,7].

We have demonstrated for the first time the possible use of fetal HRV variables obtained by NI-FECG in the detection of fetal deterioration. The first case reflected that, despite the disturbed UA, UV, and DV hemodynamics, the fetal HRV variables were normal. This indicated the compensatory ability of the autonomic mechanisms of regulation. Since all variables detected via ultrasound were abnormal, we found a mosaic of evidence. Therefore, the inclusion of NI-FECG in the program of management helped to achieve better fetal maturity in the first case. The possibilities of fetal distress detection using NI-FECG were shown in the other 2 cases. The second case demonstrates that fetal HRV values have been very useful in the detection of fetal compromise. Fetal HRV parameters were good predictors of stillbirth in the third case.

We could conclude that STV, LTV, AMo, and SI are very valuable biophysical markers of fetal distress, as determined previously [9]. The calculation of the fABAS reflected the absence of the evolutionarily determined process of the neurological maturation in FGR and fetal distress in these cases. This case series demonstrated that fetal autonomic tone investigation could be of great practical use in early-onset FGR. Fetal autonomic regulation is involved in the fetal biophysical activity and deteriorated in fetal compromise. The usage of NI-FECG in early FGR is a novel diagnostic option that requires further trials.

In conclusions, NI-FECG could be a prospective method for the detection of fetal distress in early FGR. The variables of beat-to-beat variations, fetal HRV, and the fABAS should be investigated as biophysical markers of fetal deterioration.

Conflict of interest

No potential conflict of interest relevant to this article was reported.

Ethical approval

The study was approved by the Research Council and Ethical Committee of Kharkiv Medical Academy of Postgraduate Education, No 24.0417p and performed in accordance with the principles of the Declaration of Helsinki.

Patient consent

All participants gave their informed consent to participate in the study. The patients provided written informed consent for the publication and the use of their images.

References

- Hoyer D, Żebrowski J, Cysarz D, Gonçalves H, Pytlik A, Amorim-Costa C, et al. Monitoring fetal maturation-objectives, techniques and indices of autonomic function. Physiol Meas 2017;38:R61-88.
- 2. Frusca T, Todros T, Lees C, Bilardo CM; TRUFFLE Investigators. Outcome in early-onset fetal growth restriction is best combining computerized fetal heart rate analysis with ductus venosus Doppler: insights from the trial of umbilical and fetal flow in Europe. Am J Obstet Gynecol 2018;218:S783-9.
- 3. Fuchs T. Values of T/QRS ratio in pregnancies complicated by intrauterine growth restriction. J Perinat Med 2016;44:751-7.
- 4. Nelson KB, Sartwelle TP, Rouse DJ. Electronic fetal monitoring, cerebral palsy, and caesarean section: assumptions versus evidence. BMJ 2016;355:i6405.
- David M, Hirsch M, Karin J, Toledo E, Akselrod S. An estimate of fetal autonomic state by time-frequency analysis of fetal heart rate variability. J Appl Physiol (1985) 2007;102:1057-64.
- Fanelli A, Magenes G, Campanile M, Signorini MG. Quantitative assessment of fetal well-being through CTG recordings: a new parameter based on phaserectified signal average. IEEE J Biomed Health Inform 2013;17:959-66.
- 7. Olofsson P, Ayres-de-Campos D, Kessler J, Tendal B, Yli BM, Devoe L. A critical appraisal of the evidence for using cardiotocography plus ECG ST interval analysis for

fetal surveillance in labor. Part I: the randomized controlled trials. Acta Obstet Gynecol Scand 2014;93:556-68.

- Lakhno I. Fetal non-invasive electrocardiography contributes to better diagnostics of fetal distress: a crosssectional study among patients with preeclampsia. Ann Acad Med Singapore 2015;44:519-23.
- Guzman-Velazquez BP, Lakhno IV, Diaz-Mendez A. HRV descriptors for fetal distress assessment in pregnancy with fetal growth restriction. In: Arabnia HR, Deligiannidis L, Tinetti FG, Tran QN, editors. Proceedings of the 2018 International Conference on Biomedical Engineering & Science BIOENG'18; 2018 Jul 30–Aug 2; Las Vegas, NV. [place unknown]: CSREA Press; 2018. p.13-7.
- Hoyer D, Kowalski EM, Schmidt A, Tetschke F, Nowack S, Rudolph A, et al. Fetal autonomic brain age scores, segmented heart rate variability analysis, and traditional short term variability. Front Hum Neurosci 2014;8:948.
- 11. Hoyer D, Tetschke F, Jaekel S, Nowack S, Witte OW, Schleußner E, et al. Fetal functional brain age as-

sessed from universal developmental indices obtained from neuro-vegetative activity patterns. PLoS One 2013;8:e74431.

- 12. Behar J, Andreotti F, Zaunseder S, Oster J, Clifford GD. A practical guide to non-invasive foetal electrocardiogram extraction and analysis. Physiol Meas 2016;37:R1-35.
- Reinhard J, Hayes-Gill BR, Yi Q, Hatzmann H, Schiermeier S. Comparison of non-invasive fetal electrocardiogram to Doppler cardiotocogram during the 1st stage of labor. J Perinat Med 2010;38:179-85.
- 14. Fuchs T, Grobelak K, Pomorski M, Zimmer M. Fetal heart rate monitoring using maternal abdominal surface electrodes in third trimester: can we obtain additional information other than CTG trace? Adv Clin Exp Med 2016;25:309-16.
- Velayo CL, Funamoto K, Silao JNI, Kimura Y, Nicolaides K. Evaluation of abdominal fetal electrocardiography in early intrauterine growth restriction. Front Physiol 2017;8:437.